

Cellular and Molecular Biology

E-ISSN: 1165-158X / P-ISSN: 0145-5680

www.cellmolbiol.org



Boric acid protects against cyclophosphamide-induced oxidative stress and renal damage in rats

Mustafa Cengiz

Department of Elementary Education, Faculty of Education, Siirt University, Siirt, Turkey

Correspondence to: mustafacengizogu@gmail.com

Received April 24, 2018; Accepted September 12, 2018; Published September 30, 2018

Doi: http://dx.doi.org/10.14715/cmb/2018.64.12.3

Copyright: © 2018 by the C.M.B. Association. All rights reserved.

Abstract: The worldwide increase in the rate of cancer incidence also leads to a significant increase in the use of chemotherapeutic agents. Unfortunately, the optimal clinical usefulness of these agents is heavy restricted by a high incidence of several organ toxicity and as well reason oxidative stress and bring about changing in antioxidant status. Kidney toxicity is a side effect often encountered with cyclophosphamide (CPM) which is commonly used in most cancer chemotherapy. The present study aims on the assessment of the probable defensive efficacy of Boric acid (BA) against CPM-induced oxidative stress and renal damage in rats. Based upon our investigation results with oxidative stress markers and light microscopic findings, it can be concluded that BA significantly reduced CPM induced oxidative stress and renal damage. As far as we know, high dose (200 mg/kg) of BA are the first study on the prevention of kidney damage caused by CPM. It is thought that the renoprotective effects of BA may be due to an increase in the activity of the antioxidant protection system and also inhibition of lipid per oxidation.

Key words: Boric acid; Cyclophosphamide; Renoprotective; Lipid peroxidation; Oxidative stress; Nephrotoxicity.

Introduction

The kidney is a vital organ that has important tasks in organizing many biological processes including elimination of metabolic waste products and in the regulation of extracellular fluids, electrolyte composition and acidbase balance. The toxic effects of drugs on the kidney are both widespread and an expected fact, which can disrupt any or all of the kidney function (1). Numerous different drugs, chemicals and certain metals cause acute and chronic kidney damage. CPM is an anticancer drug known to cause kidney damage in humans and animals (2). Depending on the use of CPM, tubular area necrosis and fibrosis, enlargement of glomeruli and inflammation occur, which causes kidney damage. Sufficient information about the pathogenic mechanism of CPM-induced kidney damage is not available in the literature. However, kidney damage may be associated with oxidative stress, as the metabolites of CPM cause the formation of ROS. Many studies have shown that antioxidants protect cells against harmful effects of drugs and chemical substances (3).

BA is a naturally occurring trace element with antioxidant properties. Apart from its traditional use in health services, many areas including industry, agriculture are also widely used (4). In experimental studies, two hypotheses have been raised about the biochemical and physiological role of BA in living organisms. In principle, BA can act both in response to hormone action and cell-membrane functions that affect both transmembrane signals and the movement of regulatory ions (5). On the other hand, BA may play a role as a metabolic manager in some enzymatic systems. At the same time, BA increases the amount of reduced glutathione in the body, reducing the effects of oxidative damage and inhibiting the production of other ROS (6). In light of the above information, this study is to investigate the potential protective effect of BA on oxidative stress and kidney damage caused by CPM in rats.

Materials and Methods

99% pure boric acid, a boron compound, and CPM (Sigma-Aldrich, Darmstadt, Germany) were purchased from a commercial company. BA and CPM were implemented as i.p..

Experimental Protocol

In this study, twenty four Sprague Dawley male rats weighing 180-240 gr were used. Rats were kept in controlled laboratory conditions where they were fed with pellets and tap water. Randomly divided into 4 groups each containing 6 rats. The rats were kept in the auto control chambers at $45 \pm 50\%$ humidity, at a temperature of 22 ± 2 ° C, for 12 hours in daylight and in the dark. All animal procedures monitored in this study were approved by Eskişehir Osmangazi University Animal Welfare Committee (Ethics Committee No: 2018/648-1). BA and CPM dissolved in distilled water. Control group animals were treated with 0.5 mL of saline for 6 days. On CPM group animals, CPM (200 mg / kg) was administered on the fourth day of the experiment (7). BA group animals received BA (200 mg/kg) for 6 days. Animals belonging to BA + CPM group were treated with BA for 6 days and CPM with BA on the fourth day of the experiment. On the seventh day of the experiment, animals in all experimental groups were anesthetized to evaluate blood and kidney tissues (8).

Light Microscopic Evaluation

Kidney tissues were insert small pieces and permanent in Bouin's solution. Latering dehydration in mounting series of ethanol, tissue samples were shined in xylene, and next fixed in paraffin and 5–6 lm thick sections were prepared. Sections were marked with Haematoxylin–Eosin (H–E) and Masson's trichrome (Masson).

Biochemistry assays

The serums were obtained from the blood samples by centrifugating for 10 min at 3000 rpm. Serum GSH, MDA, GPx, CAT, NOx, BUN and Cre levels were analyzed with an automated biochemical auto-analyzer (HITACHI-917).

Statistical analysis

The results were expressed as the mean \pm standard error of the mean. Statistical analysis was performed followed by one-way analysis of variance (ANOVA) With Tukey's multiple interval test, p < 0.001 was accepted statistically. Triplicate samples taken from each animal were taken and the results were expressed as an average for each animal.

Results

BA guards renal function

BUN and serum Cre are markers of renal dysfunction. As seen in Figure 1-2, levels of serum BUN and Cre were considerably (p < 0.001) increased in the CPM group when compared to the control and BA groups. BUN and Cre values in the BA + CPM group, which had been pre-protected with BA for 3 days, decreased

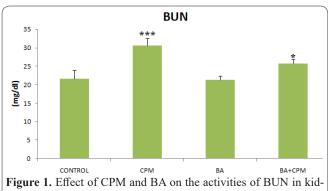

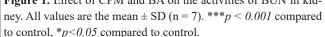

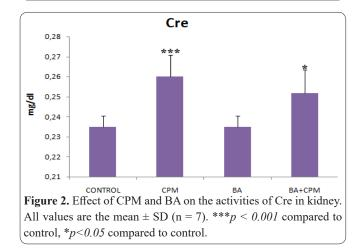

significantly in comparison with the group given CPM only (p < 0.05).

BA is protective against oxidative stress

The effects of BA on MDA and NOx, known as oxidative strees parameters, levels were shown in Figure 3. The level of MDA, indication of lipid peroxidation, was notably (p < 0.001) increased in the CPM group compared to the control and BA groups. However, MDA level in the BA+CPM group considerably decreased in comparison with the group only given CPM (p < 0.05). The level of NOx was significantly (p < 0.001) increased in the CPM group compared to the control and BA groups (Figure 4). But, NO level in the BA+CPM group considerably decreased in comparison with the group only given CPM (p < 0.05).

BA strengthens antioxidant system

The effect of BA on the activity of antioxidant enzymes including CAT, GSH and GPx is shown in Table 1. As seen in Table 1, the activity of CAT, GSH and GPx were considerably (p < 0.001) decreased in the CPM group compared to the control and BA groups. In contrast, CAT, GSH and GPx levels in the BA+CPM group considerably increased when compared to the group just given CPM.

BA protects kidney from harmful effects of CPM

Histopathologic examination of the kidney in the control and BA groups showed normal architecture, that is to say glomerular structure, small capsular area, proximal convoluted tubules and epithelial cells in distal convoluted tubules were normal, and the boundary of the visceral layer and

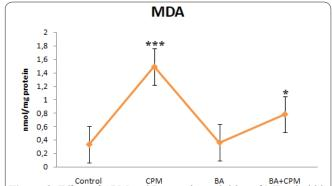

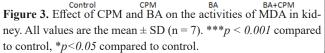

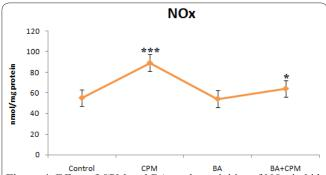

Figure 4. Effect of CPM and BA on the activities of NOx in kidney. All values are the mean \pm SD (n = 7). ***p < 0.001 compared to control, *p<0.05 compared to control.

	GSH (nmol/mg protein)	GPx (nmol/mg protein)	CAT (U/mg protein)
Groups	Mean ± SD	Mean ± SD	Mean ± SD
Control	$38,2 \pm 2,25$	$7,3 \pm 0,25$	$38,3 \pm 1,01$
CPM	$25{,}79\pm1{,}37^{\mathrm{a}}$	$4,1 \pm 0,13^{a}$	$18,1 \pm 0,25^{a}$
BA	$38,71 \pm 1,23$	$7,5 \pm 0,14$	$39{,}5\pm0{,}07$
BA+CPM	$32,3 \pm 1,02^{b}$	$6,7 \pm 0,41^{ m b}$	$24,7 \pm 0,17^{\rm b}$

Table 1 GSH GDv and CAT levels of the complex taken from rate

^a; *p* < 0,001, ^b; *p* < 0.05.

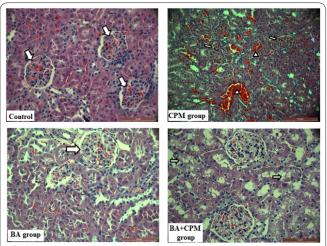

Figure 5. Histopathological observations showing effects of BA on CPM-induced renal toxicity changes in kidney. Thin arrow: bleeding foci, Head Arrow: vascular congestion, arrow: constriction in bowman interval (H&E).

the parietal layer of the renal capsule were shined. In the CPM group, glomerular atrophy and fragmentation, prominent enlargement of the capsule cavities, damage to the parietal layer of the visceral layer and renal capsule, vacuolization in several inflammatory epithelial cells, turbidity in the structure of epithelial cells and cell fragments in the tubules were present. In the kidney sections of the group given CPM with BA significant improvement was seen in Figure 5.

Discussion

CPM is a widely used anticancer and immunosuppressive drug. Notwithstanding its therapeutic effects, CPM may have certain deleterious side effects and so cause damage to certain organs like the liver (9) brain (10), lung, kidney (3) and bone marrow (11). The toxic property of CPM are associated with two active metabolites, phosphoramid and acrolein (12). While phosphoramide possesses antineoplastic activity, acrolein may cause nephrotoxicity (13), lipid peroxidation, structural change and antioxidant activity alteration. (14). For this reason, research into finding a drug or substance to be used as a complementary healer with CPM will help reduce CPM-induced kidney damage. Several studies have confirmed that CPM induces kidney toxicity by rising the oxidative stress specifically (3,13,15). One of the studies related to toxicity caused by CPM emphasized that 200 mg / kg CPM causes pathological symptoms, such as glomerular degeneration, hypercellularity and shrinkage in the kidney tissue (16). Goudarzi et al. (7) reported in one of their studies that 200 mg/kg CPM caused a rise in serum BUN and Cre levels. Apart from destruction of the renal function, MDA and NO levels

had increased while GSH, SOD, GPx and CAT activities had decreased. In the same study, researchers reported significant injuries to the kidney (haemorrhage, tubular necrosis/degeneration, tubular dilatation, and leukocyte cell leukaemia). In another study, Koss and Lavin (17) investigated adverse effects of CPM on various organs of the rat. They reported that a single dose of CPM (200 mg/kg) caused necrosis of tubular epithelium in experimental animals. In similar study Sadeghi et al (18) investigated protective effects of hydroalcoholic extract of Lavandula officinalis L. in renal toxicity induced by CPM (200 mg/kg). They emphasized that CPM caused a rise in Cre and BUN, MDA levels and a significant drop in GSH, CAT, and SOD levels. In parallel with the studies mentioned above, in the kidney sections just given CPM were observed hemorrhage foci, vascular congestion, restriction in the bowman capsule and glomerular damage. On the other hand, biochemical data showed that In CPM experimental group, BUN, Cre and MDA levels increased while GSH, GPx, NOx and CAT levels decreased. Our results were in line with the literature.

BA is a naturally occurring trace element with its antioxidant properties. The antioxidant mechanism of BA has not yet been fully elucidated (19); however, it is a well-known component of cell membrane functions and enzymatic reactions (20, 21). BA reduces oxidative stress and scavenges ROS (22). Experimental studies have also shown that BA has protective effects against oxidative stress, hepatotoxicity, pancreatic injury, genotoxicity and cardiotoxicity (8). Furthermore, BA administration dropped prostate cancer cell proliferation by reducing intracellular Ca⁺² reserves and signalling, which are important in apoptosome formation (23). BA might also have an indirect defensive effect on cell death, that is, apoptosis. It increases anti-oxidant levels (most likely by preventing GSH reduction) and restrictions inflammatory processes by reducing intracellular ROS and Ca+2 levels and lastly, reduced TNF- α and ROS levels prevent apoptotic cell death (24). In a previous study, BA supplementation (200 mg/kg) was shown to reduce lipid peroxidation (MDA and NO) by increasing antioxidant activity such as GSH, SOD and CAT and, and it was reported that no toxic effect could be observed in the group administered 200 mg/kg BA alone (8). In another study, 100 mg/ kg/day BA was also used in doses and once not revealed to be poisonous to rodents administered for a short time (4 weeks or less) (25). Coban et al. (26) reported that BA guarded the liver, kidney and brain tissues of rats against malathioninduced cellular damage. Sogut et al. (27) revealed that MDA levels increased significantly in alcohol-induced tissue damage, while GSH, GPx, and CAT levels decreased. In the group given 100 mg/kg BA together with

alcohol, there was a significant decrease in the MDA level, while an increase was observed in the GSH, CAT and GPx levels. Our biochemical and histological findings are consistent with those of the studies mentioned above (Figure 1 and Tables 1). In conclusion, our results suggest that BA has protective effects on nephrotoxicity, apoptosis and oxidative stress caused by CPM (Figures 1-5 and Table 1). The results of current study revealed that the renoprotective effects of BA might be linked to enhancing the activity of the antioxidant guard system and inhibiting lipit peroxidation as well. Likewise, BA preserves ells and increases proliferation after the tissue has been damaged in rats.

Interest conflict

None

References

1. Choudhury D, Ahmed Z (2006) Drug-associated renal dysfunction and injury. Nat Clin Pract Neph. 2(2):80-91.

2. Joy J, Nair C (2008) Amelioration of cisplatin induced nephrotoxicity in Swiss albino mice by Rubia cordifolia extract. J Can Res Ther. 4(3),111-5.

3. Said E, Elkashef WF, Abdelaziz RR (2016) Tranilast ameliorates cyclophosphamide-induced lung injury and nephrotoxicity. Can. J. Physiol. Pharmacol. 94 ,347–358.

4. Murray FJ (1998) A comparative review of the pharmacokinetics of boric acid in rodents and humans. Biol.Trace. Elem. Res. 66,331–341.

5. Hunt CD (1994) The biochemical effects of physiologic amounts of dietary boron in animal nutrition models. Environ Health Perspect. 35-43.

6. Cengiz M (2018) Hematoprotective effect of boron on cyclophosphamide toxicity in rats. Cellular and Molecular Biology. 62-65.

7. Goudarzia M, Khodayara MJ, Tabatabaeib SMTH, Ghaznavic HFI, Mehrzadi S (2017) Pretreatment with melatonin protects against cyclophosphamide-induced oxidative stress and renal damage in mice. Fundamental & Clinical Pharmacology. 625–635.

8. Ince S, Keles H, Erdogan M, Hazman O, Kucukkurt I (2012) Protective effect of boric acid against carbon tetrachloride-induced hepatotoxicity in mice. Drug Chem. Toxicol. 35(3):285-92.

9. Stankiewicz A, Skrzydlewska E, Makiela M (2002) Effects of amifostine on liver oxidative stress caused by cyclophosphamide administration to rats. Drug Metab. Drug Interact. 19, 67–82.

10. Zarei M, Shivanandappa T (2016) Neuroprotective effect of Decalepis hamiltoni on cyclophosphamide-induced oxidative stress in the mouse brain. J. Basic Clin. Physiol. Pharmacol. 27, 341–348.

11. Que L, He L, Yu C et al (2016) Activation of Nrf2-ARE signaling mitigates cyclophosphamide-induced myelosuppression. Toxicol. Lett. 262, 17–26.

12. Kern JC, Kehrer JP (2002) Acrolein-induced cell death: a caspase influenced decision between apoptosis and oncosis/necrosis. Chem. Biol. Interact. 139, 79–95.

13. Singh M, Kumar N, Shuaib M, Garg VK, Sharma A (2014) A review on renal protective agents for cyclophosphamide induced nephrotoxicity. World J. Pharm. Sci. 3, 737–747.

14. Abraham P, Isaac B (2011) The effects of oral glutamine on cyclophosphamide-induced nephrotoxicity in rats. Hum. Exp. Toxicolo. 30, 616–623.

15. Sinanoglu O, Yener AN, Ekici S, Midi A, Aksungar FB (2012) The protective effects of spirulina in cyclophosphamide induced nephrotoxicity and urotoxicity in rats. Urolo. 80 1392.

16. Mansour DF, Salama AAA, Hegazy RR, Omara EA, Nada SA (2017) Whey protein isolate protects against cyclophosphamideinduced acute liver and kidney damage in rats. Journal of Applied Pharmaceutical Science Vol. 7 (06), pp. 111-120.

17. Koss LG, Lavin P (1970) Effects of a Single dose of cyclophosphamide on various organs in the rat. II. Response of urinary bladder epithelium according to strain and sex. J Natl Cancer Inst. 44(5),1195-200.

18. Sadeghi A, Kalantar M, Molavinia S, Houshmand G, Bahadoram M, Mahdi EM, Goudarzi M (2017) Ameliorative effects of hydroalcoholic extract of Lavandula officinalis L. on cyclophosphamideinduced nephrotoxicity in mice J Nephropathol. 6(4), 324-332.

19. Pawa S, Ali S (2006) Boron ameliorates fulminant hepatic failure by counteracting the changes associated with the oxidative stress. Chem. Biol. Interact. 160, 89-98.

20. Nielsen FH (1991) Nutritional requirements for boron, silicon, vanadium, nickel, and arsenic: current knowledge and speculation. FASEB J. 5, 2661-2667.

21. Hunt CD (1996) Biochemical effects of physiological amounts of dietary boron. J. Trace Elem. Exp. Med. 9, 185–213.

22. Ince S, Kucukkurt I, Demirel HH et al. (2014) Protective effects of boron on cyclophosphamide induced lipid peroxidation and geno-toxicity in rats. Chemosphere 108:197–204.

23. Henderson K, Stella SL, Kobylewski S, Eckhert CD (2009). Receptor activated Ca(2+) release is inhibited by boric acid in prostate cancer cells. PLoS One 4(6): e6009.

24. Sogut I, Paltun SO, Tuncdemir M, Ersoz M, Hurdag C (2018) The antioxidant and antiapoptotic effect of boric acid on hepatoxicity in chronic alcohol-fed rats. Canadian Journal of Physiology and Pharmacology, 2018, Vol. 96, No. 4 : pp. 404-411.

25. Weir RJJ, Fisher RS (1972) Toxicologic studies on borax and boric acid. Toxicol Appl Pharmacol. 23, 351 364.

26. Coban FK, Ince S, Kucukkurt I, Demirel HH, Hazman O (2014) Boron attenuates malathion-induced oxidative stress and acetylcholinesterase inhibition in rats. Drug Chem. Toxicol. 0148-0545.

27. Sogut I, Oglakci A, Kartkaya K, Ol KK, Sogut MS, Kanbak G, Inal ME (2015) Effect of boric acid on oxidative stress in rats with fetal alcohol syndrome. Exp. Ther. Med. 9(3), 1023-1027.